

Case Report

Paradoxical Reaction in an Immunocompetent Internal Medicine Resident Suffering from Tubercular Lymphadenitis

N.S Neki¹, Neeraj Joshi², Gagandeep Singh Shergill², Amritpal Singh³, Narendra Kumar Meena², Amanpreet Kaur⁴, Amandeep Singh Dhanju², Aarti Vaid², Deepali Kausahal²

¹Professor, ²Junior Resident, ³Senior Resident, Department Of Medicine, Govt. Medical College and Guru Nanak Dev Hospital, Amritsar, India, 143001 ⁴Consultant Gynaecologist, District Hospital, Fatehgarh Sahib, Punjab, India.

Corresponding Author: N.S Neki

ABSTRACT

A tuberculosis associated Paradoxical Reaction (PR), aka tuberculosis associated immune reconstitution inflammatory syndrome (TB-IRIS) is defined as the worsening of clinical or radiological findings, following the initiation of appropriate antitubercular treatment, in the absence of evidence of disease relapse or any another probable diagnosis. PR is not uncommon. It is reported in up to 35% of immunocompromised patients with HIV co-infection and in fewer than 5% of immunocompetent patients. We are presenting a case of PR in an immunocompetent host, who is an internal medicine resident, discussing the entity and also highlighting the occupational health hazards in health care workers (HCWs).

Key words: Paradoxical reactions (PR) in tuberculosis; PR in an immunocompetent host; TB-IRIS; Nosocomial TB in HCWs.

CASE PRESENTATION

A second year internal medicine resident at Govt. Medical College and Guru Nanak Dev Hospital, Amritsar developed high grade fever with chills and rigors alongside night sweats. The fever got relieved by antipyretics only to reappear again. There was no history of burning micturition, loss of weight or loss of appetite. The complete blood examination showed haemoglobin to be 10gram% with anemia of chronic disease in peripheral blood film, ESR 67 at the end of the first hour. Total leucocyte count was 6700 with neutrophils being 68% and lymphocytes as 30%. The typhi dot (IgM) was tested positive while antigen testing for malaria

was tested negative. The blood and urine cultures were sterile. The chest x-ray was normal. The patient was put on intravenous ceftriaxone and tablet azithromycin for one week. The patient also took a full course of antimalarials by himself during this week. The fever and night sweats continued with appearance of dry cough as the newest symptom. Sputum for Acid fast bacilli examination and culture was requested. Mantoux test was also ordered. While the cultures came negative, the Mantoux at 17mm size was highly suggestive of tuberculosis. Meanwhile, the cough became severe. CECT of the chest was done and it showed enlargement of hilar lymph nodes with necrotic areas suggestive

ISSN: 2249-9571

tuberculosis (picture 1). Serum anti nuclear antibody assay, serum calcium levels, serum angiotensin converting enzyme levels were requested to look for other possible causes of hilar lymphadenopathy. All were in the normal range. CECT and Mantoux based probable diagnosis of tubercular hilar lymphadenitis was made and the patient was started on antitubercular treatment (ATT). The symptoms started to improve. The fever subsided and the cough totally resolved. The patient remained thoroughly compliant. But after around 25-27 days of initiation of rebound ATT, there was a symptomatology and in much severe form. The cough was wild and severe. The patient was unable to speak in even short sentences. The speech was markedly interrupted with bouts of violent cough. There was sudden onset of dyspnoea which became progressively severe every passing day. Keeping in mind the possibility of drug resistance, cartridge based nucleic acid amplification technique to test drug resistance (CB-NAAT-R) was requested. It turned out to be negative. Laboratory examination was again done to check for any superadded infection and it was nonsignificant. CECT was requested and it showed enlarged mediastinal lymphnodes, the size of whom had increased than the previous film. It also showed involvement of newer lymph nodes as well. There was accompanying collapse of the lower part of the right lung (picture 2). The chest X-ray also showed massive hilar lymphadenopathy which was not appreciable in previous Xray (picture 3). Endoscopy based ultrasound guided transneedle aspiration (EBUS) of bronchial specimens was done. polymerase chain reaction examination of the samples confirmed of mycobacterium. After excluding non compliance, drug resistance, drug reaction or superimposed secondary infections - the probable diagnosis of paradoxical reaction or TB-IRIS was made. The patient was started on shorttapering course oral corticosteroids. ATT was continued as previously. The patient improved again. He has completed his full course of ATT, is CBNAAT negative and his CECT has showed resolution of lymphadenopathy and collapse. He is now hale and hearty.

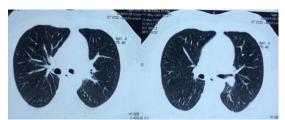

Fig1- showing enlarged hilar lymphadenopathy with necrotic areas

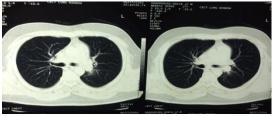

Fig 2 showing enlarged mediastinal lymph nodes and collapse of right lower lung

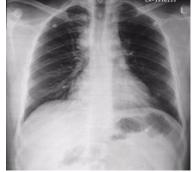

 $Fig\ 3\ showing\ massive\ hilar\ lymphaden pathy.$

DISCUSSION

Paradoxical reactions during ATT (new or recurrent TB symptoms or signs occurring after initial response to treatment) although more common in HIV-TB co infection after initiation of ART, may also occur in patients irrespective of HIV infection or ART. These paradoxical believed to reflect reactions are immunologically mediated deterioration rather than ATT failure. IRIS is believed to result from disregulated recovering immune responses, leading exaggerated to inflammation directed at the opportunistic pathogens. IRIS may be associated with certain infectious (e.g. mycobacteria, varicella zoster and cytomegalovirus) or it can be of non-infectious etiology when associated with autoimmune or neoplastic conditions. [1]

Enlargement of the existing nodes is the most common manifestation, seen in around 25% of the patients with tubercular lymphadenitis. PR may have central nervous system manifestations like development of tuberculous meningitis and new or enlarging tuberculomas. While pulmonary manifestations may include recurrent fevers, worsening pulmonary infiltrates and enlarging pleural effusions. [2]

Paradoxical TB-IRIS is a "diagnosis of exclusion". Its diagnosis is based on: [3]

- 1. Characteristic clinical presentation,
- 2. Temporal relationship to the initiation of ART and
- 3. Exclusion of alternative explanations for clinical deterioration.

Important differentials to the entity beingsuperimposed opportunistic infections, drug reaction, treatment failure (e.g. due to non compliance or drug resistance), and treatment relapse. These conditions must clearly be excluded to make the diagnosis of IRIS.

The most accepted theory behind pathogenesis of paradoxical response is the "immune restitution or reconstitution "theory which suggests the phenomenon to be the interplay between host's immune and direct effect response the **[4-6]** mycobacterial products. Protein derivatives of mycobacteria in active tuberculosis lead to depression of delayed type of hypersensitivity response due to activation of monocytes. This results in increased interleukin levels that lead onto a state of immunosuppression. Also, specific antigens such as D-Arabino-D-galaction from tubercle bacilli lead to production of immunosuppressive concentration prostaglandin-E2. When ATT is started, the mycobacterial load gets significantly reduced. This leads to "reversal" of the and cytokine patterns cellular phenomenon described as "immunological restitution or reconstitution." restitution leads to inflammatory response resulting in a paradoxical phenomenon. An "overwhelming immunorestitution" may produce excessive immunopathological damage at the tissue level. The clinical severity of paradoxical deterioration is dependent on the exactness and appropriateness of immune recovery.

The treatment is largely symptomatic. Most of the times only reassurances or simple pain killers are enough as large number of cases recover well without any complications. The complicated ones require use of immunomodulators such as steroids or infliximab [7] along with appropriate surgical necessary and interventions. A tapering- short course of steroids in the management of PR has widely been used with success.

Although not so uncommon, the case report on TB-PR or TB-IRIS hereby is discussed to increase the clinical acumen of the Indian physicians dealing with about one third of the total tuberculosis patients of the world. While on one hand, the common causes for recurrence or worsening of symptoms during treatment (failure, resistance, relapse) warrant stoppage of first line ATT; the ATT must be continued in cases of TB-PR. A profound knowledge of the condition along with good follow up is pivotal for good management of the cases.

Second and equally important part of the discussion is the risk of nosocomial TB amongst health care workers (HCWs). Owing to the simple logic that probability of nosocomial transmission of tuberculosis is higher than the transmission occurring in the general population, prevalence tuberculosis in health care workers (HCWs) is considerably higher than that in the general population. There is plenty of data across, Africa, [8,10] India, [9] and Europe that substantiates this fact. The incidence being 11.2 cases/1000 - 17.3/1000. Physicians in training were found to have a high risk of developing active tuberculosis after nosocomial transmission. That's approximately 1.5 to 3 times higher than in the general population. In a chest hospital in charge of regional tuberculosis care, the incidence was 30 to 90 times higher, and was highest among physicians. Amongst these, drug resistance was detected in 23 (49%), 18 (38%) of whom had MDR tuberculosis. [10] Shockingly, In the Hamburg Fingerprint Study, 80 % of the TB cases in HCWs were caused by infections at the workplace. In a similar Dutch study 43 % of all cases were work-related. [11]

Extremely large load of 'open' cases, delays in their diagnosis and optimal treatment, inadequate infection control measures and deficiencies in knowledge and important awareness are the factors this responsible for nosocomial transmission. Facilities to isolate infectious patients admitted to hospitals are scarce. Overcrowded wards and inpatients coupled with their poor architecture that has poor provisions for adequate ventilation and sunlight, further compound the grim scenario. [9]

There is a dire need to protect **HCWs** from nosocomial hazards. Considerable attention is needed to improve infection control practices by HCWs. Preemployment screening for active disease may not be enough to prevent the occurrence of these incidents. Detection of latent infection with interferon gamma release assays, the use of preventive treatment are things of future that can save the skin of HCWs and their role should be evaluated in Indian setup. The guidelines and legal frameworks are already there in books. Perhaps it's the "will" that is lacking, and that too at numerous levels. Keeping a high index of suspicion among colleagues with TB symptoms warranting prompt action to address the situation, might perhaps, be the first step in right direction.

Financial support and sponsorship: Nil Conflicts of interest: There are no conflicts of interest

REFERENCES

1. French MA. HIV/AIDS: immune reconstitution inflammatory

- syndrome: a reappraisal. Clin Infect Dis 2009; 48:101-7.
- 2. Cheng VC, Yam WC, Woo PC, et al. Risk factors for development of response paradoxical during antituberculosis therapy in HIVnegative patients. Eur J Clin Microbiol Infect Dis 2003; 22(10):597-602.
- 3. Meintjes G, Lawn SD, Scano F, et al. Tuberculosis associated immune reconstitution inflammatory syndrome: case definitions for use in resource-limited settings. Lancet Infect Dis 2008; 8(8):516-23.
- 4. Chambers ST, Hendrickse WA, Record C, Rudge P, Smith H. Paradoxical expansion of intracranial tuberculomas during chemotherapy. Lancet 1984;2:181-4.
- 5. Marshall BG, Chambers MA. Central nervous system tuberculosis the paradox of the host immune response. J Infect 1998;36:3-4.
- 6. Cheng VC, Yuen KY, Chan WM, Wong SS, Ma ES, Chan RM. Immunorestitution disease involving the innate and adaptive response. Clin Infect Dis. 2000 Jun;30(6):882-92
- 7. Hsu Denise C, Faldetta Kimberly F, Pei Luxin, Sheikh Virginia, Utay Netanya S, Roby Gregg, etal .A Paradoxical Treatment for a Paradoxical Condition: Infliximab Use in Three Cases of Mycobacterial IRIS. Clin Infect Dis.2016; 62: 258
- 8. Engelbrecht Michelle, Rensburg André van. Rau Asta. Yassi Annalee, Spiegel Jerry, O'Hara Lyndsay et al. Tuberculosis and blood-borne infectious diseases: workplace conditions and practices of healthcare workers at three public hospitals in the Free State. Southern African Journal of Infect Dis. Vol 30, 2015; 23-28
- 9. Rao KG, Aggarwal AN, Behera D. Tuberculosis among physicians in

N.S Neki et al. Paradoxical Reaction in an Immunocompetent Internal Medicine Resident Suffering from Tubercular Lymphadenitis

- training. Int J Tuberc Lung Dis. 2004 Nov;8(11):1392-4.
- 10. Tuberculosis as an occupational hazard for health care workers in Estonia. Krüüner A, Danilovitsh M, Pehme L, Laisaar T, Hoffner SE,
- Katila ML. Int J Tuberc Lung Dis. 2001 Feb;5(2):170-6.
- 11. Tuberculosis in healthcare workers; Nienhaus A., Pneumologie. 2009 Jan; 63(1):23-30. doi: 10.1055/s-0028-1100828. 2009 Jan 9.

How to cite this article: Neki NS, Joshi N, Shergill GS et al. Paradoxical reaction in an immunocompetent internal medicine resident suffering from tubercular lymphadenitis. Int J Health Sci Res. 2017; 7(5):388-392.
