UISB International Journal of Health Sciences and Research

www.ijhsr.org

ISSN: 2249-9571

Case Report

Anomalous Aortic Origin of Left Vertebral Artery- A Case Report

Megha Rapotra, Joseph Abraham, Anshu Sharma

Department of Anatomy, Government Medical College and Hospital, Chandigarh, India.

Corresponding Author: Joseph Abraham

Received: 22/04/2015

Revised: 16/05/2015

Accepted: 18/05/2015

ABSTRACT

Aim: The anatomical and morphological variation of origin and course of prevertebral segment of vertebral artery is necessary for cardiothoracic surgeries and endovascular interventions.

Materials and Methods: Present variation was found in formalin fixed adult cadaver in department of Anatomy, Government Medical College and Hospital, Chandigarh during routine dissection of thorax.

Results: Normally vertebral artery arose from subclavian artery. In present case left vertebral artery was arising from arch of aorta between left common carotid and left subclavian artery.

Conclusion: An understanding of variability of vertebral artery remains most important in angiography and surgical procedures in thorax, head and neck regions.

Key words- Arch of aorta (AOA), Brachiocephalic trunk (BCT), Common carotid artery (CCA) Left vertebral artery (LVA), Right vertebral artery (RVA), Vertebral artery (VA), Subclavian artery (SA).

INTRODUCTION

Vertebral artery is the first branch of subclavian artery on both sides. This artery ascends between longus colli and scalenus anterior muscle into foramen transversarium of 6th cervical vertebra. Then it ascends through the foramen transversarium of all the above cervical vertebra. It passes through neck and then enters cranial cavity. At the lower border of pons, it joins its fellow to form basilar artery. Anomalous origin of vertebral artery from various other sources like arch of aorta, brachiocephalic trunk and common carotid artery has been presented by different authors from time to time. Aortic origin of vertebral artery is rare. ^[1] Detail knowledge of anomalous origin of supraaortic arteries is important in head and

neck surgery, in invasive procedures of neck and for patients who have to undergo four vessel angiography in an emergency. Knowledge of presence of this anomaly becomes even more important in era of carotid artery stunts, vertebral artery stunts and therapeutic options for intercranial interventions.^[2]

MATERIALS AND METHODS

Present observation about anomalous origin of vertebral artery was made in an adult male cadaver during routine dissection in Department of Anatomy, Government Medical College and Hospital, Chandigarh. Both right and left arteries were observed for their origin, relation with esophagus, length and diameter.

RESULTS

Right vertebral artery was normal in origin from right subclavian artery and was lateral to esophagus. It was found that left vertebral artery originated from arch of aorta as an independent branch between left common carotid and left subclavian arteries and was posterolateral to esophagus. The measurements were done by using digital vernier caliper. Lengths of both vertebral arteries were measured from their origin to entry into point of the foramen transversarium of 6th cervical vertebra. The length was 78.6 mm on left side and 30.8mm on right side. The diameter of both vertebral arteries were also measured at two points, one at the origin and second just before the artery enters into foramen transversarium of 6th cervical vertebra. Diameter on the right and left side was 4.76mm and 3.76 mm respectively .The abnormal left vertebral artery was colored and photographed. (Fig 1)

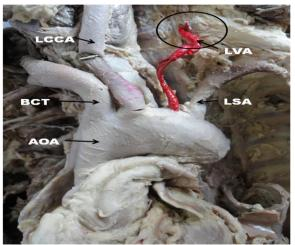

Fig 1: AOA : Arch of aorta BCT : Brachicephalic trunk LCCA : Left common carotid artery LVA : Left vertebral artery LSA : Left subclavian artery

The origin of left vertebral artery from arch of aorta between left subclavian and left common carotid artery.

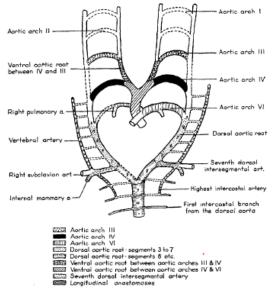

Fig 2: Schematic diagram indicating various components of embryonic aortic arch complex in human embryo. Components which do not normally persist in adult are indicated by broken outlines

Courtesy to- Alexander Barry

DISCUSSION

In humans, development of vertebral arteries begins at 7mm embryonic stage. In the cervical region, the branches of somatic intersegmental arteries of successive segments became interconnected bv of longitudinal anastomosis, formation which are formed in three situations, precoastal, post coastal and post transverse anastomoses. The vertebral artery is formed by post coastal longitudinal anastomosis during the 7-18 mm embryonic stage (32-40 days). The longitudinal anastomosis is formed between the first and the seventh cervical intersegmental arteries The proximal segments of the intersegmental arteries except the seventh regresses. The main stem of the seventh intersegmental artery becomes subclavian artery and the longitudinal anastomosis becomes the vertebral artery arising from subclavian artery. The first part of the VA is formed by the dorsal division of the seventh cervical intersegmental artery. The second part of vertebral artery is formed from the post coastal anastomosis between the1st to 6th cervical intersegmental arteries. The third part of vertebral artery is derived from the spinal branch of the 1st cervical Intersegmental artery. (Fig 2). ^[3-5]

Previous studies suggested left vertebral artery of aortic origin results from 6^{th} persistence of proximal part of intersegmental artery as a prevertebral part of vertebral artery. ^[6-8] Others suggested it was persistence of 7th intersegmental artery. ^[9,10] The proximal parts of the segmental arteries are exposed to longitudinal tension and bending due to caudal shifting of the aorta resulting in retarded blood flow and abnormal connections between longitudinal channels (vertebral artery) and subclavian artery or aorta.^[11] In present case, VA arises from aortic arch, it was assumed that vertebral artery (1st part) originate from dorsal branch of 6th intersegmental artery instead of left 7th intersegmental artery. Hence it became a branch of arch of aorta. According to Mumma et al, aortic arch anomalies were also due to chromosomal 22 q deletion. ^[12]

Manv variations have been documented in literature about the anomalous origin of vertebral artery from brachiocephalic trunk, right common carotid artery, left subclavian artery, right internal carotid artery and thyrocervical trunk. ^[9,13,14] Most common variation of left vertebral artery is, as a branch of aortic arch in approximately 80% of reported cases. Branching order in those cases from right to left side, right BCT, left CCA, LVA, and left SA. ^[15] Similar pattern has also been reported by Anson BV and Mcvay CB in 64.9%.^[16]

Unilateral anomalous origin of vertebral artery has been reported by most of the authors. ^[7,9,14-18]

A single case with bilateral anomalous origin of vertebral artery was published, in which RVA originated from right common carotid artery and LVA from common trunk with left subclavian artery. [13]

A study in Japanese population did not find sex difference in incidence of anomalous origin of left vertebral artery; ^[20] although in an Indian study anomalous origin of LVA was found in 5 out of 6 females and only single case of anomalous origin of left vertebral artery was seen in male. ^[18]

The incidence of anomalous origin of left vertebral artery has been noted as 2.4-5.8%. ^[20,21]

Some other cases of anomalous origin of left vertebral artery were mentioned in literature. The anomalous origin of left vertebral artery from arch of aorta was reported in 2.5 %, 1-3%, 5%, 1.79%, 2.4-5.8%, 6%, 8%, 3.1-8.3% of cases. ^[18,22,15,23,7,17,24-27] Single case of aortic origin of left vertebral artery had recorded. ^[2,28,29] Other authors reported the same in 4 cases , 6 out of 85 cases and 7 out of 828 cases. ^[30-32]

Left vertebral artery arising from arch of aorta between left common carotid and left subclavian arteries were found in 2.4-5.8 %, 4-6 %, 5%, 16.67% 28.6% cases. [15,14,2,3]

Vertebral arteries were usually unequal in size, the left being larger than right. ^[28] It was not applicable in present study as it was found the diameter of right vertebral artery was more (4.76.mm) than left (3.76 mm). Some other authors reported, diameter of prevertebral part of left vertebral arteries were 2.5mm, 3.1mm and 5.51mm respectively. ^[33,7,6] According to Cruveilhier, left vertebral artery reduce to a small twig but the right vertebral artery being of a normal diameter.

In present study both vertebral arteries were entering into foramen transversarium of 6^{th} cervical vertebra. In another study vertebral artery entered 6^{th}

cervical vertebra in 88%, 7th cervical vertebra in 5%, and 5th cervical vertebra in 7%. ^[17] Another author reported the artery to enter 6th,7th,5th and 4th cervical vertebra in 94.9%,0.3%.3.3% and 1.6% cases respectively. ^[34] Therefore knowledge regarding anomalous origin and course of VA is necessary for surgeon to avoid complication in head and neck region.

Not only anomalous origin of right vertebral artery, but also its origin from various other arteries like arch of aorta in 9 cases and from carotid artery was observed. ^[21] It was found that, right vertebral artery originating from aortic arch in 9 cases, from brachiocephalic trunk in 3 cases, from right common carotid artery in 16 cases, single case from right internal carotid artery and 13 cases of right vertebral artery with double origin. ^[9] 2 cases with aberrant right vertebral artery were noted, out of which one is from thyrocervical trunk and the other from common carotid artery.^[14] Origin of right vertebral artery from right common carotid artery was observed in 13.3 % and 0.18% cases. ^[19,35,36]

CONCLUSION

Knowledge of anomalous origin of vertebral artery is an important entity as it is responsible for the supply of major parts of the brain. Due to lack of thorough knowledge of anomalous origins of the great vessels, angiography can be difficult. If the vertebral arteries are not identified in their normal position, this finding can be misinterpreted as the vessels being congenitally absent. This information is important for cardiothoracic surgery.^[14] Present case resemble in origin given by Imre et al ,Panicker et al, and Albayram et al and is probably resulted from persistence of proximal part of 6th intersegmental artery. ^{[6-}

ACKNOWLEDGEMENT

We thank Dr Anshu Sharma, assistant professor, Dept of Anatomy, for assistance and comments that greatly improved the manuscript. We thank our colleagues from Department of Anatomy, Government Medical College and Hospital, Chandigarh who provided insight and expertise that greatly assisted the research, although they may not agree with all of the interpretations of this paper.

REFERENCES

- 1. Radhakrishna Shetty K et al.2013. Abnormal origin of the left vertebral artery: A case study. International Journal of Biomedical Research. 04 (05)
- 2. Jayanthi. V. et al.2010. Anomalous origin of the left vertebral artery from the arch of the aorta:review of th literature and a case report. Folia Morphol Vol. 69, No. 4, pp. 258–260.
- 3. Surya E, Anitha V. 2014. Anomalous origin of left vertebral artery arising from the arch of aorta and its embryological basis. International Journal of Anatomy and Research, 2(3):537-40. ISSN 2321- 4287.
- 4. Boyad. 1972. Human Embryology: prenatal development of form and function: 4th edition: 270-271
- 5. Alexander B, The aortic arch derivatives in the human adult, page no 222
- 6. Imre N, Yalcin B, Ozan H. 2010.Unusual origin of the left vertebral artery. Int J Anat Var (IJAV);(3): 80–82
- Panicker HK et al. 2002. Anomalous origin of left vertebral artery: embryologicalbasis and applied aspects. J Anat Soc India, 51: 234–235.
- Albayram S, Gailloud P, Wasserman BA. 2002.Bilateral arch origin of the vertebral arteries. AJNR Am J Neuroradiol.; (23): 455–458.
- 9. Lemke A J, Benndorf G.1999. Anomalous origin of the right vertebral artery: review of the literature and case report of right vertebral artery origin distal to the left subclavian artery. Am J Neuroradiol (20): 1318-1321.

- 10. Nelson ML and Sparks CD. 2001.Unusual aortic arch variation: Distal origin of common carotid arteries. Clin Anat.; (14): 62–65.
- Vorster.et al.1998. Abnormal origin of internal thoracic and vertebral arteries. Clinical Anatomy (11): 33-37.
- 12. Mumma K, Matsuoka R, Takao A.1999.Aortic arch anomalies associated with chromosome 22q11 deletion (CATCH 22). Pediatr Cardiol, 20: 97–102.
- 13. Glunic v et al.1999. Anomalous origin of both vertebral arteries. Clinical anatomy.12 (4):281-4
- 14. Koenigsberg RA et al.2003 .Unusual vertebral artery origins: examples and related pathology. Catheter Cardiovasc Interv (59):244–250.
- 15. Ligege P, L Scholtz.2004. Rare variation in the origin of the right vertebral artery, SA journal of radiology. p 34-35
- Anson BV, Mcvay CB. 1971 .Surgical anatomy. 5th Ed.WB Saunders, Philadelphia
- 17. Bergman et al.2012.Vertebral arteries. University of Iowa Health Care, Virtual Hospital, ed. Illustrated Encyclopedia of Human Anatomic Variation: Opus II: Cardiovascular System: Arteries: Head, Neck and Thorax.
- 18. Soubhagya R N et al.2006.Anatomical organization of aortic arch variations in india:embryological basis and review.J Vasc Bras:5 (2):95-100.
- 19. Tsai IC et al .2007.Vertebral and carotid artery anomalies in patients with aberrant right subclavian arteries. Pediatr Radiol (37) : 1007-1012
- 20. Koh-ichi yamaki et al.2006 .Anatomical study of the vertebral Japanese studies. anatomical science international;81):100-106
- 21. Ka-Tak W, Lam WW, Yu SC. 2007.MDCT of an aberrant right subclavian artery and of bilateral vertebral arteries with anomalous origins. AJR Am J Roentgenol; (188): W274-275

- 22. Nurcan Imre, Bulent Yalcin, Hasan Ozan. 2010.Unusual origin of the left vertebral artery. International Journal of Anatomical Variations.; 3:80-82
- 23. Dasler EH, Anson BJ. 1959. Surgical anatomy of the subclavian artery and its branches. Surg Gynecol Obstetrics,108: 149–174.
- 24. Manyamaet al.2011. A variant branching pattern of the aortic arch:a case report. Journal of cardiothoracic surgery; 6 (1): 29.
- 25. Patasi B, Yeung A, Goodwin S, Jalali A.2009. Anatomical variation of the origin of the left vertebral artery. International Journal of Anatomical Variations (2):83–85.
- 26. Patil et al.2012. Study on branching pattern of aortic arch in Indian. Anatomy & cell biology; 45 (3): 203-206
- Singla RK, Sharma T, Sachdeva K.
 2010 .Variant origin of left vertebral artery. International Journal of Anatomical Variations (3):97–99.
- Kubikova E et al. 2008. A variable origin of the vertebral artery. BratislLek Listy (109):28–30.
- 29. Manohar Ughade et al .2012. Anomalous arch of aorta giving rise to left vertebral artery, International Journal of Biological & Medical Research. 3 (4):2452-2454.
- Komiyam et al.2001. High incidence of arterial dissection associated with left vertebral artery of aortic origin. Neurologia medico-chirurgica; 41 (1): 8-12.
- Bhattarai C and PP Poudel.2010.Study on the variation of branching pattern of arch of aorta (Nepalese).Nepal Med Coll J. 12 (2): 84-86.
- 32. Iyer, A. Ananthanarayana. 1927; Some anomalies of origin of the vertebral artery'. Anatomical records 62 ,(Pt 1): 121.
- 33. Cheryl M et al.2015. Atypical vertebral artery: embryological explanation and implications in neck surgery,

international journal of anatomical variation (8):1-3

- 34. Hamilton W. J , J. D. Boyd, and H. W. Mossman.1972. "Cardiovascular system," in Human Embryology, Prenatal Development of Form and Function, The Macmillan Press London, UK, (4th edition) pp. 269–271
- 35. Palmer F J.1977. Origin of the right vertebral artery from the right common

carotid artery: angiographic demonstration of three cases. Br J Radiol; (50) : 185-187.

36. Ishihara.H.2011.Combination of Rare Right Arterial Variation with Anomalous Origins of the vertebral Artery, Aberrant Subclavian Artery and Persistent Trigeminal Artery : a Case Report. Interventional Neuroradiology, (17): 339-342.

How to cite this article: Rapotra M, Abraham J, Sharma A. Anomalous aortic origin of left vertebral artery- a case report. Int J Health Sci Res. 2015; 5(6):667-672.

International Journal of Health Sciences & Research (IJHSR)

Publish your work in this journal

The International Journal of Health Sciences & Research is a multidisciplinary indexed open access double-blind peerreviewed international journal that publishes original research articles from all areas of health sciences and allied branches. This monthly journal is characterised by rapid publication of reviews, original research and case reports across all the fields of health sciences. The details of journal are available on its official website (www.ijhsr.org).

Submit your manuscript by email: editor.ijhsr@gmail.com OR editor.ijhsr@yahoo.com