# International Journal of Health Sciences and Research

ISSN: 2249-9571

Case Report

# **Intrascrotal Solitary Plexiform Neurofibroma: A Case Report**

Shanmugapriya. M, Geetha Prakash, Eswari V, Archana. S, Praveen E

Department of Pathology, Meenakshi Medical College and Research Institute, Kanchipuram, Tamil Nadu, India.

Corresponding Author: Shanmugapriya M

Received: 30/03/2015 Revised: 24/04/2015 Accepted: 27/04/2015

#### **ABSTRACT**

Neurofibroma is a benign peripheral nerve sheath tumor that can occur in a variety of sites. They are classified into cutaneous, subcutaneous and plexiform subtypes. Plexiform neurofibromas are the least common variant and are pathognomonic for Neurofibromatosis -1. The following is a case report of 53yr old man with solitary plexiform neurofibroma of the scrotum. This rare benign tumor has the potential for malignant transformation and the present case is unique as there were no other manifestations or family history of NF-1.

**Key words:** neurofibroma, plexiform neurofibroma, scrotum.

# **INTRODUCTION**

Plexiform neurofibroma is a benign peripheral nerve sheath tumor arising from proliferation of all neural elements and surrounds multiple nerve fascicles. It is usually associated with other features of neurofibromatosis1 (NF-1) an autosomal dominant disorder with an incidence of 1 in 2500-3500 birth. [1] It may also occur as an isolated lesion without definitive evidence of NF-1. [2] Plexiform NF arise in various parts of the body including cranio facial subcutaneous. region. paraspinous, mediastinum, viscera and retroperitoneum. Plexiform NF involving the genito urinary tract is rare, with bladder, upper urinary tract and genital involvement reported in decreasing order of frequency. [3] They are associated with 5 % risk of malignant transformation. [4] The following is a case report of 53 year old man having

isolated plexiform neurofibroma of the scrotum.

#### CASE REPORT

A 53-year-old man was admitted to our hospital in the surgery department with complaints of gradually enlarging mass and discomfort in both scrotums for six years. . He gave a history of on and off pain and fever for the past 2 years. There was no history of trauma, voiding complaints, or signs and symptoms related to genitourinary disease. He had no significant past medical history nor family history. Systemic unremarkable. Local examination was examination showed a large firm painless, non-transilluminating, and diffuse mass beneath the scrotal wall. Both the testis is normal; however, because of the presence of large mass, relation of the mass with epididymis and spermatic cord could not be exactly located. No hernia was detected.

Laboratory investigations were within normal limits. Clinically the case was diagnosed as bilateral scrotal lymphedema. The patient was scheduled for reduction surgery. The lesion was dissected from the surrounding tissues along with the excess scrotal wall, and it was noted that the mass did not involve the other surrounding structures. The specimen was sent for histopathological examination.

We received a skin covered soft tissue mass measuring 21 x 18 x 9 cm with multiple warty growth of the skin. Cut surface showed diffuse grey white mass which was soft and firm in consistency. Microscopic examination showed warty hyperplasia of the epidermis overlying a benign neoplasm composed of enlarged nerve fascicles of spindle shaped cells with elongated wavy nuclei in a stroma of fibrillary collagen and large foci of myxomatous change. In between plexiform masses were focal areas of inflammatory cell collections and small and medium sized blood perivasculitis. vessels with Immunohistochemical study of the spindled Schwannian cells showed positivity for S 100 and also positivity for epithelial membrane antigen (EMA) in perineural cells. A final histopathological diagnosis of intrascrotal solitary plexiform neurofibroma was given.



Figure: 1. Excised scrotal wall mass

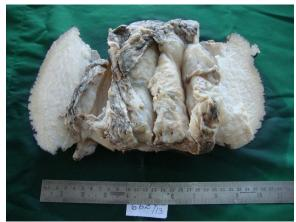

Figure: 2. Cut surface showing diffuse grey white mass.

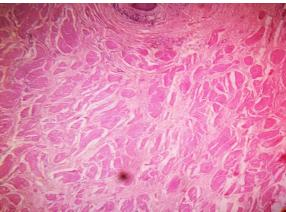

Figure: 3. Bundles of nerve fascicles. H&E 10X

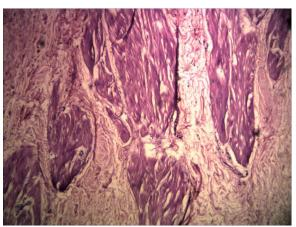

Figure: 4. Enlarged nerve fascicles of spindle shaped cells with elongated wavy nuclei. H&E~40X

In our case pathological findings were similar to those reported in the literature. Our case had the largest size and immunohistochemical findings strongly supported our diagnosis.

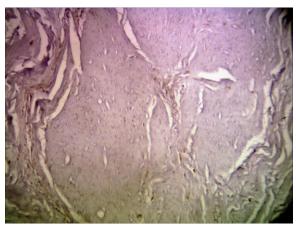

Figure: 5. S-100 Showing positivity

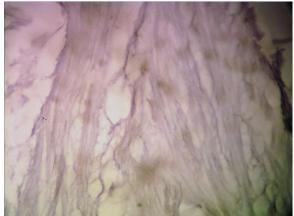

Figure: 6. EMA Showing positivity in perineural cells.

## **DISCUSSION**

Scrotal tumours were mostly extra testicular arising from spermatic cord and epididymis. Benign mesenchymal scrotal tumours are leiomyoma, fibroma, lipoma, hemangioma and epidermoid cyst. [5] Few cases of isolated scrotal neurofibromas have also been reported. [5,6]

Neurofibromas occur as solitary, diffuse or plexiform lesions with varying clinical and pathological findings. These were well demarcated tumours unencapsulated consisting of an admixture of Schwann cells, perineurial-like cells and fibroblasts.[7] Plexiform neurofibromas generally occur in early childhood. They occur in any location neck, scalp, tongue, major nerves, sinonasal tract, larynx, salivary gland and inguinal region. Presence of plexiform neurofibroma is

virtually pathognomonic of NF-1. occur in only 17% of cases of NF I but some patients with small solitary plexiform neurofibromas may not have NF-1. [4] Isolated plexiform neurofibromas have been reported in cauda equina, pedal, penile, skin, bladder, buccal, salivary gland and oral cavity [9-14] Grossly they are ill-defined nodular or multinodular growth with bag of worm appearance. The tumor consists of proliferation of Schwann cells, fibroblasts and axons with associated thick collagen Hypercellularity, pleomorphism and mitosis may be seen. Presence of increased mitotic activity may be indicative of malignant transformation. The tumor is positive for s100 protein in a small subset of cells and EMA positive perineurial cells are common in plexiform but not in ordinary neurofibromas. [7]

## **CONCLUSION**

Plexiform neurofibromas should be carefully monitored, because 5% may turn into malignant peripheral nerve sheath tumors. It is necessary to distinguish isolated neurofibroma from neurofibroma associated with NF1, because recurrence and malignant potential are more in neurofibroma associated with NF1.

#### **REFERENCES**

- Victor Nwagbara, Maurice Asuquo, Samuel Akpan, DianabasiEduwem, Ayodele Omotoso, TheophilusUgbem " Giant Solitary Intramuscular Cystic Plexiform Neurofibroma of the Thigh: A Case Report and Literature Review. International Journal of Case Reports in Medicine: 2013 Vol. 2013
- Luciana S. Marocchio, Michele C. Pereira, Cléverson T. Soares, Denise T. Oliveira Oral plexiform neurofibroma not associated with neurofibromatosis type I: case report Journal of Oral Science 2006: 48: 157-160
- 3. Rallis E, Ragiadakou D. Giant plexiform neurofibroma in a patient with

- neurofibromatosis type I. Dermatol Online J. 2009 May 15;15(5)
- 4. Abhishek Sharma, ParamaSengupta, Anjan KR Das. Isolated Plexiform Neurofibroma of the Tongue J Lab Physicians 2013;5:127-9.
- Mohammad Mehdi Hosseini, BitaGeramizadeh,Saeedshakeri and Mohammad HosseinKarimi.Intrascrotal solitary neurofibroma. Urol Ann. 2012 May-Aug; 4(2): 119–121
- FikretErdemir, BekirSühaParlaktas, Nihat Uluocak, NurperOnukFiliz, BeratAcu, Resit Dogan Köseogluetal. Intrascrotal extratesticular neurofibroma: a case report Marmara Medical Journal 2008: 21 (1):064-067
- 7. Weiss SW and Goldblum JR (2001).Benign tumors of the peripheral nerves in Enzinger and Weisss Soft Tissue Tumors,5thedn (St Louis, MO: Mosby) pg. 825
- 8. Bruce m.wenig. Atlas of head and neck pathology. second edition.saunders Elsevier
- 9. Shahina Bano, Akhila Prasad, Sachchida Nand Yadav, VikasChaudhary, and Namrata Sachdeva. Elephantiasis neuromatosa of the lower limb in a patient with neurofibromatosis type-1: a

- case report with imaging findings. J PediatrNeurosci.2010; 5(1): 59–63.
- Maher JD, Thompson GM,Loening S, Platz CE. Penile plexiform neurofibroma: case report and review of the literature. J Urol 1988; 139(6):1310-2
- 11. Winfield HN, Catalona WJ. An isolated plexiformneurofibroma of the bladder.J Urol. 1985 Sep;134(3):542
- 12. S., Suramya, Shashikumar, Pratibha, H.S., Shreeshyla, Kumar G., Sheela. Solitary PlexiformNeurofibroma of the Gingiva: Unique Presentation in the Oral Cavity. Journal of Clinical and Diagnostic Research: JCDR
- 13. Hemlata T Kamra, Sunita S Dantkale, Khushboo Birla, Pankaj W Sakinlawar and Paresh H Bharia. Plexiform neurofibroma in the submandibular gland along with small diffuse neurofibroma in the floor of the mouth but without neurofibromatosis-1: a rare case report ecancer 2013, 7:313
- 14. Simou N, Zioga A, Zygouris A, Pahatouridis D, Charalabopoulos K, Batistatou A.Plexiformneurofibroma of the caudaequina: a case report and review of the literature. Int J SurgPathol. 2008 Jan;16(1):78-80

How to cite this article: Shanmugapriya. M, Prakash g, Eswari V et. al. Intrascrotal solitary plexiform neurofibroma: a case report. Int J Health Sci Res. 2015; 5(5):554-557.

\*\*\*\*\*\*\*