International Journal of Health Sciences and Research

ISSN: 2249-9571

Case Report

Extensive Renal Calcification due to Tuberculosis

Kailash Rameshwardas Gindodia¹, Abdul Ahad Aslam Ansari², Mohammad Mobin Siddiui³

¹Associate Professor, ²First Year Surgery Resident, Associate Professor in Urology; ACPM Medical College, Dhule, Maharashtra, India.

Corresponding Author: Abdul Ahad Aslam Ansari

Received: 21/02//2014 Accepted: 29/03/2014 Revised: 20/03/2014

ABSTRACT

Tuberculosis remains a worldwide scourge and its incidence appears to be increasing due to various factors, such as the spread of Human Immunodeficiency Virus (HIV) and Acquired Immunodeficiency Virus (AIDS). The insidious onset and non-specific constitutional symptoms of genitourinary tuberculosis (GUTB) often leads to delayed diagnosis and rapid progression to a non functional kidney. Due to haematogenous dissemination of TB, there is potential risk of involvement of the contra-lateral kidney too. We report a case of Extensive Renal Calcification due to Tuberculosis in a 37 year old male presenting with symptoms of vague abdominal pain, burning micturition and pyuria, who was treated with AKT and was operated later.

Keywords: Nephrocalcinosis, Genitourinary Tuberculosis, Sterile Acid Pyuria, Langhans Giant Cells

INTRODUCTION

Genito-urinary tuberculosis constitutes the single largest group of extrapulmonary tuberculosis in all age groups. It is estimated that 15-20% of cases with primary pulmonary tuberculosis are likely to develop genito-urinary tuberculosis later, of which kidney alone or along with bladder or ureter is affected in more than 70% cases. [1]

CASE REPORT

A 37 years old male, presented with dull aching right flank pain since last 1 year with burning micturition since 1month, passing purulent urine since 13 days and fever since 7 days. On examination, the

patients' weight and height were normal. His vitals were normal. The central nervous system, cardiovascular system and abdomen were normal. USG revealed a hyperechoic shadow of the whole right kidney. X-Ray KUB (Fig. 1) of the patient showed an extensive calcification of the right kidney. Three consecutive morning Urine sample showed acid fast bacilli and culture was positive for Mycobacterium tuberculosis. His Blood urea and Serum Creatinine were normal so a CT IVU (Fig. 2) was done which revealed a Non- Functioning Right Kidney with Normal functioning Left Kidney.

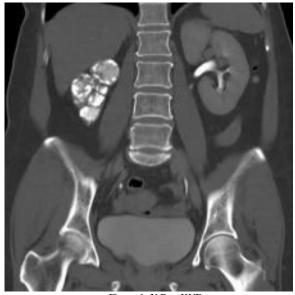

Figure 1. X Ray KUB.

RESULT

Patient was managed by AKT followed by Right NephroUreterectomy.

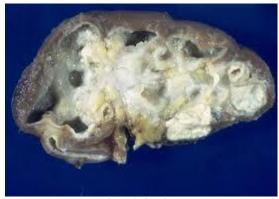

Figure 1. Specimen.

DISCUSSION

urinary tuberculosis Today, infrequent and renal calcification is not uncommon. but associated ureteral are rare. [1] IVU has calcifications traditionally been the gold standard tool to diagnose and evaluate urinary tuberculosis, but CT is the most sensitive method of identifying renal/ureteral calcification. [1] In our case, owing to extensive disease, the calcification was clearly visible on the CT IVU. Calcification in the ureteral wall may

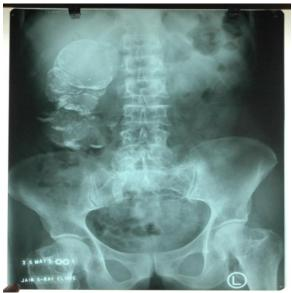

Figure 2. CT IVU.

The Specimen (Fig. 3) was sent for Histopathological Examination. It showed Langhans Giant Cells (Fig. 4).

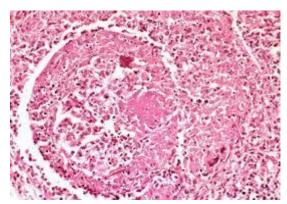

Figure 4. Histopathological Slide.

also be seen in schistosomiasis, but calcification of the kidney extending along the ureter is virtually diagnostic of tuberculosis. ^[2] Ureteral calcification in tuberculosis is intraluminal and appears as a cast of the ureter, which is thickened and not dilated. ^[2] This patient had received complete ATT for pulmonary tuberculosis. Despite this, he developed extensive renal disease. Therefore, in patients with a history of treated primary tuberculosis, physicians should be highly suspicious for tuberculosis

in other organs to avoid irreversible damage, and in case of 'Sterile Acid Pyuria', culture for tuberculosis must be done.

CONCLUSION

Renal tuberculosis is believed to be secondary to hematogenous dissemination of Mycobacterium tuberculosis from primary focus in lungs. The bacilli get implanted in the blood vessels close to glomeruli, lead to destruction of renal parenchyma, by caseation necrosis, which slough out into a calyx, reach bladder via ureter or heal spontaneously. Healing occurs by formation of reticula around lesions which mature into fibrous tissue, and later attract calcium salts. [3] The manifestations of urogenital tuberculosis have been reported to vary from one to ten years after the onset of primary in the lungs. [1] The diagnosis of renal tuberculosis is often a problem because of its protean manifestations and the problem is further compounded because the duration of the history may not always have relationship to the severity of the disease. The symptoms most commonly seen are frequency of micturition (44%), renal pain, burning micturition in 24% and hematuria in 20%. Irregular fever and constitutional symptoms are seen in about 20% of the cases. [4] Still rarely, one might see a presentation as a renal cortical mass. [5] Persistence of pyuria with sterile culture on routine media should lead to a strong suspicion of renal tuberculosis. A definite diagnosis is established by isolation of tubercle bacilli in the early morning specimens of urine. Plain X-ray abdomen may show calcification in renal area as seen in our patient.

Intravenous urography is required for assessment of lesions and renal function. ^[4,5]

Renal calcification has been reported in 7.5-24% cases of renal tuberculosis. ^[1,3,5,6] The incidence has been on the rise due to

increased survival of these following therapy or due to secondary infections or stricture formation. [6,7] Three types of calcifications have been noticed in renal tuberculosis: (i) Diffuse spotty calcification; (ii) Large calcified abscess; and (iii) Medium sized calcification causing deformity of calyx. [8] Calcification is more common in severe cases of renal tuberculosis. The bacilli persist even in nonfunctioning, calcified kidney though urine may be negative for Mycobacterium tuberculosis. [9,10] The exact pathogenesis of calcification in renal tuberculosis is not known. It has been postulated that damage of tubular cell membrane results in intracellular accumulation of cations like calcium. This further impairs the already compromised cellular respiration oxidation, thus resulting in cell death. The disintegration of nucleoprotein phospholipids from dead cells liberate phosphate ions which forms lime salts of calcium phosphate and carbonate in proportion similar to that of bone. [11]

Chemotherapy and surgery have been the mainstay of treatment of renal tuberculosis. Antitubercular drugs have to be given for one year even if kidney is non-functional. Nephrectomy has been indicated in a non-functioning, calcified, tuberculous kidney or a grossly compromised kidney due to destructive ureteric pathology or repeated secondary infections. [13]

REFERENCES

- Colabawall BN. Reflections on urogenital tuberculosis. Indian J Urology1990,6:51-59.
- 2. Nair NS, Thomas K, John JP, Mathew OA. A review of 1000 cases of childhood tuberculsis at Trivandrum. Indian J Child Health 1961,10: 558-566.
- 3. Gow JG. Genitourinary tuberculosis-

- A 7 year review. Brit J Urol 1979,51:239-44.VOLUME 32-MAY 1995
- 4. Singh SM, Shriniwas/ Wadhwa SN, Chabra JS, Raju DV. The problems of genito-urinary tuberculosis in India. Indian J Surgery 1975, 37: 310-317.
- 5. Singh GR, Choudhury P, Narula M, Jairam G, Prajapati NC.Tubercular renal cortical mass. Indian Pediatr 1990,27:1303-1305.
- 6. Dolev F, Babs A, Nussinowitz N. Frequent occurence of renal calculi in tuberculous kidneys in Israel. Urology 1985, 26: 544-545.
- 7. Feldstein MS, Sullivan MJ, Banonsky LH. Ureteral involvement in genitourinary tuberculosis. Urology 1975, 6:175.
- 8. Cosbie Ross J. Calcification in genitourinary tuberculosis. Brit J Urol 1970, 42: 656-660.

- 9. Cosbie Ross J. Calcification and reversal of urine in genito-urinary tuberculosis. Proc R Soc Med 1962, 55: 971.
- 10. Gow JG. Renal calcification in genitourinary tuberculosis. Brit J Surg 1965, 52: 283-288.
- 11. £appel DF. Disturbances of Nutrition (Calcification). *In:* Muir's Textbook of Pathology. 8th edn. Ed. Cappel DF. London, ELBS and Edward Arnold Publishers Ltd, 1964, pp 116-121.
- 12. Speek WT. Tuberculosis. *In:* Textbook of Pediatrics. 14th edn.Eds. BehrmanRE, Kliegman RD, Nelson WE, Vanghan VC. Philadelphia, W.B. Saunders Co, 1992, pp 763-772.
- 13. Wong S, Lau WY. The surgical management of non-functional tuberculous kidney. J Urol 1980, 124: 187-191.

How to cite this article: Gindodia KR, Ansari AAA, Siddiui MM. Extensive renal calcification due to tuberculosis. Int J Health Sci Res. 2014;4(4):240-243.

International Journal of Health Sciences & Research (IJHSR)

Publish your work in this journal

The International Journal of Health Sciences & Research is a multidisciplinary indexed open access double-blind peer-reviewed international journal that publishes original research articles from all areas of health sciences and allied branches. This monthly journal is characterised by rapid publication of reviews, original research and case reports across all the fields of health sciences. The details of journal are available on its official website (www.ijhsr.org).

Submit your manuscript by email: editor.ijhsr@gmail.com OR editor.ijhsr@yahoo.com