Fortuitous Displacement of Maxillary Impacted Third Molar in Infra-temporal fossa: A Case Report

Dr. Deepika Vyas¹, Dr. Ashish Vyas², Dr. Prafull Pujari³, Dr. Vrushti Ramanuj⁴

¹Reader, Department of Public Health Dentistry, Vyas Dental College and Hospital, Jodhpur, Rajasthan, India. ²Professor, Department of Oral and Maxillofacial Surgery, Vyas Dental College and Hospital, Jodhpur, Rajasthan, India.

³Senior Resident, Department of Dentistry, AIIMS Rajkot, Gujarat, India. ⁴Senior Resident, Department of Dentistry, GMERS, Morbi, Gujarat, India.

Corresponding Author: Dr. Prafull Pujari

DOI: https://doi.org/10.52403/ijhsr.20240816

ABSTRACT

Impacted third molar surgery is one of the complicated dentoalveolar surgeries. By having appropriate safety measures these surgeries can be caried out without much complication. Removal of impacted third maxillary molar is frequently carried out without difficulties and low rate of intraoperative complications. Here we are presenting an uncommon case of an impacted maxillary third molar having peri-apical abscess that was unintentionally displaced into the infra temporal space during its extraction. Displaced tooth was retrieved from infratemporal fossa region under general anaesthesia. It is a very rare complication to be happen during routine surgical extraction of maxillary impacted third molar tooth.

Keywords: Maxillary third molar, Infra-temporal fossa, Displacement of tooth, Dentoalveolar surgery, Surgical Complication.

INTRODUCTION

Extraction of Impacted maxillary 3rd molar is quite a common dentoalveolar surgery and is one of the common procedures that is been performed by general dentists and oral surgeons. Maxillary third molar surgery is commonly associated with complications like fracture of tuberosity, fracture of the perforation of Schneiderian tooth, membrane, prolapse of Bichat fat pad, dislocation of roots or tooth into maxillary sinus^{1,2}. The rare and particularly challenger to manage is the third molar displacement the infratemporal into fossa. This anatomical space is located right behind the posterior wall of the maxillary sinus, so it is easy to understand how the third molar dislocation in this region is the consequence of a tuberosity fracture extended superiorly to the posterior maxillary sinus wall and the applying of an incorrect extraction maneuver.

Here, we will discuss about a case of tooth displacement during extraction into the space of infra temporal region. Although such type of mishaps has often been mentioned in oral surgery textbooks, very few cases have been reported so far. Such a mis happenings are been managed by either immediate hospitalization followed bv surgical removal of the displaced tooth under general anaesthesia with an aid of radiography for detection of exact location of displacement or by late removal via trans-antral or coronal approach³. The present report describes an uncommon and unique case of a tooth displaced into the infra-temporal fossa, unique due to post Dr. Deepika Vyas et.al. Fortuitous displacement of maxillary impacted third molar in infra-temporal fossa: a case report

operative complication of trismus but was successfully recovered within few months.

CASE HISTORY

A thirty-year-old female patient was referred to the Clinic of Oral and Maxillofacial Surgery, with a complaint of pain in the left side of face involving upper and lower 3rd molar region. Pain is been referred to left side of forehead, infra-orbital area and cervical region from past two months. No previous medical and dental history reported by the patient. Intraoral clinical examination revealed absence of the third molars in both upper and lower arch. A radiograph panoramic suggested the presence of impacted left maxilla and mandible 3rd molar. Before proceeding further, patient's written consent was taken. Extraction was planned for both 28 and 38 tooth respectively altogether as being present on same side. Mouth opening of the patient was noted down before extraction. It was 34mm. 38 was successfully extracted without any complication. While extracting 28, it was unintentional displaced deep into the infra temporal fossa.

INVESTIGATION

After such unpleasant event, patient was advised an OPG and CBCT to detect exact location of the displaced tooth. OPG and CBCT revelled displacement of tooth into left side infratemporal fossa (Fig 1).

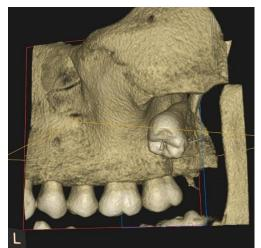

Fig 1- CBCT Showing Displaced Upper 3rd Molar in Infra-temporal Fossa

TREATMENT

Patient was hospitalized immediately and removal of displaced tooth was planned under general anaesthesia. A vestibular incision was given on left side of maxillary arch extending from first molar till third molar region. Mucoperiosteal flap was Tooth was identified in the raised. infratemporal fossa clinically as well as by comparing with the CBCT images (Fig 2). The tooth was removed only by negative pressure of the suction canula. The site was cleaned by intensive irrigation with saline followed by closure using 3-0 silk suture. Post extraction guidelines were given to the patient. Antibiotics and analgesics were prescribed to the patient to combat post extraction swelling and pain.

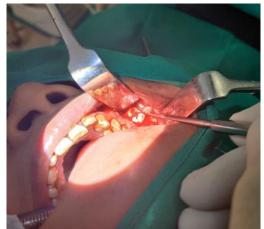

Fig 2- Clinical Photograph of Displaced Tooth

After 7 days post procedure, site of extraction was examined clinically and radiographically. During clinical examination patient reported reduction in mouth opening to 29 mm. After 10 days sutures were removed from the extraction site and physiotherapeutic exercises were advised to the patient to improve mouth opening. Patient was accessed periodically after 15 days, 30 days, and 3-month post operatively. Patient's mouth opening gradually increased by physiotherapeutic exercises and after completion of 3 months we have achieved the original mouth opening of about 34 mm which was reported to be the pre-extraction mouth opening. Patient was asked to visit on Dr. Deepika Vyas et.al. Fortuitous displacement of maxillary impacted third molar in infra-temporal fossa: a case report

periodic follow up of 3 months up to the duration of 1 year to ensure her about the gradually improvement of her health. Henceforth she addressed no further complaint.

DISCUSSION

Surgical extraction of impacted third molars is a common procedure very commonly carried out in dental clinics. Final decision to extract an impacted tooth must be based on careful assessment of potential pros and cons⁴. Surgical removal of impacted third molars is linked with mild to moderated chances of post operative complications (mostly around 9-10%)^{5,6}. Among the pre and postoperative complications related to maxillary third molar extraction, the most commonly variety reported in literature are fractures of the maxillary tuberosity and unintentional displacements of the tooth into the infratemporal fossa or Antrum of highmore¹. Use of more of apical force and incorrect surgical technique are denoted as the most frequent reason behind such accidents. But it is very rarely reported and rarely documented in the literature^{1, 2}. In spite of using correct and appropriate surgical measures, even though experienced surgeons may contribute to such mis happenings quite frequently⁷. In such a case, the patient should be thoroughly explained procedure and possible about the associated with complications the procedure. Mandibular impacted third molar has chance of developing paraesthesia and neuropraxia, if present in close proximity with the level of inferior alveolar canal². Any sort of doubt in patients mind should not be left unsolved. In the first case, referral to a skilful oral-maxillofacial surgeon is the conduct of choice; in the second case, the procedure for retrieval of the displaced tooth must be postponed to a next date when the patient fells more comfortable. In the meantime, between the first and second interventions, the patient must be under antibiotic, analgesic and antiinflammatory medication.

Therapy is based on clinical signs and symptoms, on surgeon professional working skills and on patient's condition. The complex anatomy of the Infra temporal fossa and the difficulty to obtain a good surgical exposure are among the important factors to initiate the treatment. However, as complications, such as infection, foreign body reaction or trismus, as reported in this case⁸, may increase if the retrieval is delayed. Regard less the timing of the surgery, several surgical approaches have been used successfully, like Caldwell-Luc approach or resection of the coronoid process 9,10 . The complication in all such cases is quite high and that should be considered before proceeding further. The immediate hospitalization and intraoral approach, was selected for this case because of the following reasons:

(A) To prevent fibrosis of the displaced tooth which makes the removal more difficult and possibly more complicated;

(B) The related complication is mild; the intraoral approach under general anaesthesia allows removal of such a displaced tooth with minimal risk and is highly recommended^{10,11}.

However, dental professionals face many such medical-legal problems. It is thus of utmost importance to keep each and every case documented and duly signed by the patient before and after completion of the surgery to avoid any hassle after the completion of the procedure.

CONCLUSION

In minor and major surgical procedures, the operator should prepare for such perioperative and postoperative complications along with prior information to patient about the consequences of the procedure. A proper assessment of a case should be done by thorough preoperative clinical examination and investigations such as CBCT and OPG to rule out the exact anatomical location and variation of the case. In cases CBCT plays a vital role when compared to OPG to determine the proper Dr. Deepika Vyas et.al. Fortuitous displacement of maxillary impacted third molar in infra-temporal fossa: a case report

width of surrounding bone and relation with maxillary sinus.

Declaration by Authors Ethical Approval: None Acknowledgement: None Source of Funding: None Conflict of Interest: The authors declare no conflict of interest.

REFERENCES

- Tilaveridis I, Karakostas P, Tilaveridis V, Tilaveridis S. Displacement of maxillary third molar into the infratemporal fossa. A case report. J Surg Case Rep. 2023, Mar 14;2023(3):rjad141. doi: 10.1093/jscr/rjad141.
- Battisti A, Priore P, Giovannetti F, Barbera G, D'Alessandro F, Valentini V. Rare Complication in Third Maxillary Molar Extraction: Dislocation in Infratemporal Fossa. J Craniofac Surg. 2017 Oct;28(7):1784-1785. doi: 10.1097/SCS.00000000003628.
- 3. Orr DL, 2nd. A technique for recovery of a third molar from the infratemporal fossa: case report. J Oral Maxillofac Surg. 1999; 57(12):1459-1461.
- 4. Di Nardo D, Mazzucchi G, Lollobrigida M, et al. Immediate or delayed retrieval of the displaced third molar: a review. J Clin Exp Dent 2019; 11:e55–61.
- 5. Deliverska EG, Petkova M. Complications after extraction of impacted third molars literature review. J IMAB 2016; 22:1202– 11.
- 6. Sencimen M, Gülses A, Secer S, Zerener T, Özarslantürk S. Delayed retrieval of a displaced maxillary third molar from

infratemporal space via trans-sinusoidal approach: a case report and the review of the literature. Oral Maxillofac Surg. 2017; 21:1–6.

- Giuseppe Monaco, Giselle De Santis What Are the Types and Frequencies of Complications Associated With Mandibular Third Molar Coronectomy? A Follow-Up Study. J Oral Maxillofac Surg 73(7):1246-53,2015
- Polo TOB, Momesso GAC, de Lima VN, Faverani LP, Souza FA, Garcia-Junior IR. Inappropriate Management After Accidental Displacement of Upper Third Molar to the Infratemporal Fossa May Disrupt Its Subsequent Removal. J Craniofac Surg. 2017; 28:e298–9.
- Roshanghias K, Peisker A, Zieron JO. Maxillary tooth displacement in the infratemporal fossa. Dent Res J. 2016; 13:373–5.
- Monaco G, D'Ambrosio M, De Santis G, Vignudelli E, Gatto MRA, Corinaldesi G.J Study Oral Maxillofac Surg. 2019 Jun;77(6):1116-1124.
- 11. Kocaelli H, Balcioglu HA, Erdem TL. Displacement of a maxillary third molar into the buccal space: anatomical implications apropos of a case. International journal of oral and maxillofacial surgery. 2011 Jun 1;40(6):650-3.

How to cite this article: Deepika Vyas, Ashish Vyas, Prafull Pujari, Vrushti Ramanuj. Fortuitous displacement of maxillary impacted third molar in infra-temporal fossa: a case report. *Int J Health Sci Res.* 2024; 14(8):125-128. DOI: 10.52403/ijhsr.20240816
